

Evaluation data

QRS (ms)	114
P (ms)	113
PQ (ms)	139
QT (ms)	371
QTc B. (ms)	418 (107%)
QTc disp. (ms)	69
QRS axis	87°
HR	76
AVG RR (ms)	789

Unconfirmed Report

normal heart rate sinus rhythm
vertical heart
incomplete right bundle branch block
negative T-Wave in channel III

Resting ECG Evaluation from Tue 30/01/2024 12:33

Analysed ECG HR: 76

(25 mm/s 10 mm/mV 0.05Hz - 125Hz / 50Hz true wave®)

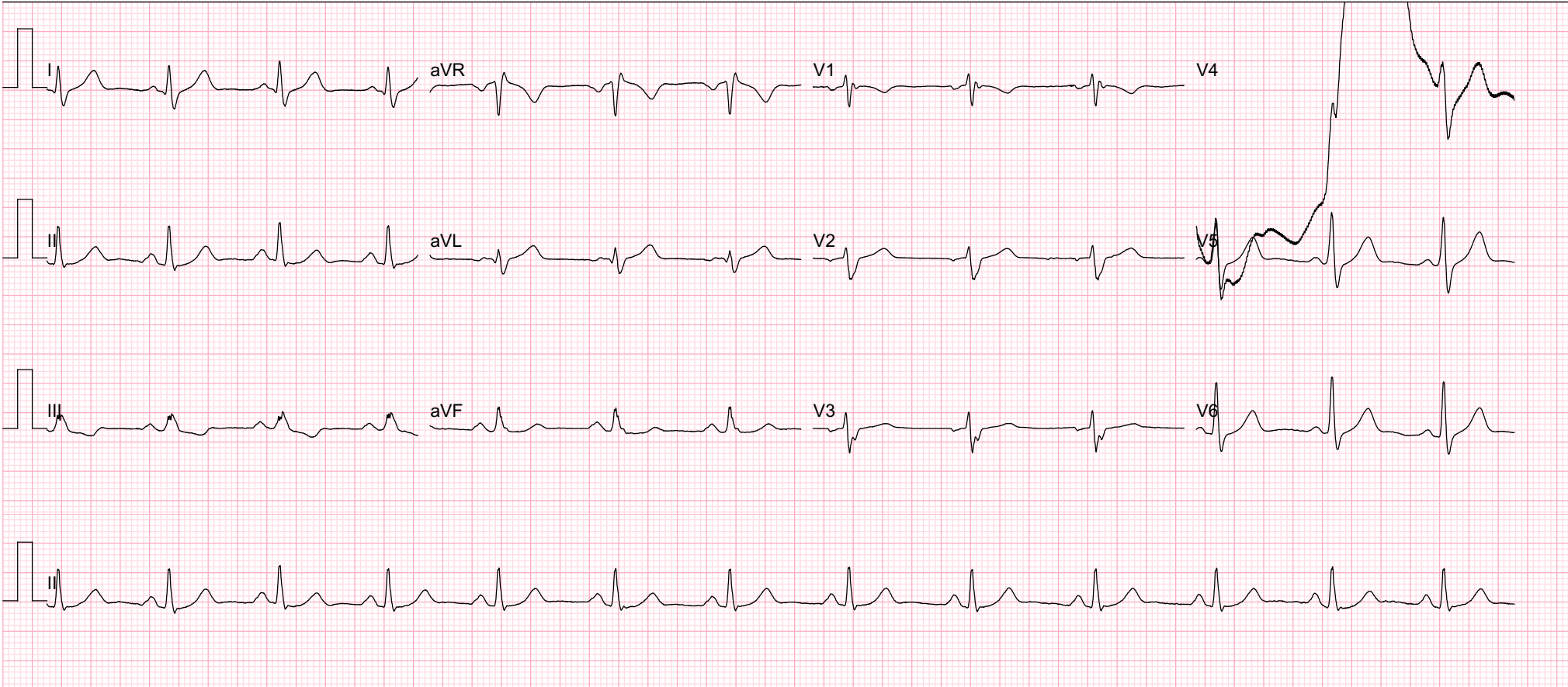

Resting ECG

Analysed ECG

HR: 76

(25 mm/s 10 mm/mV 0.05Hz - 125Hz / 50Hz true wave®)



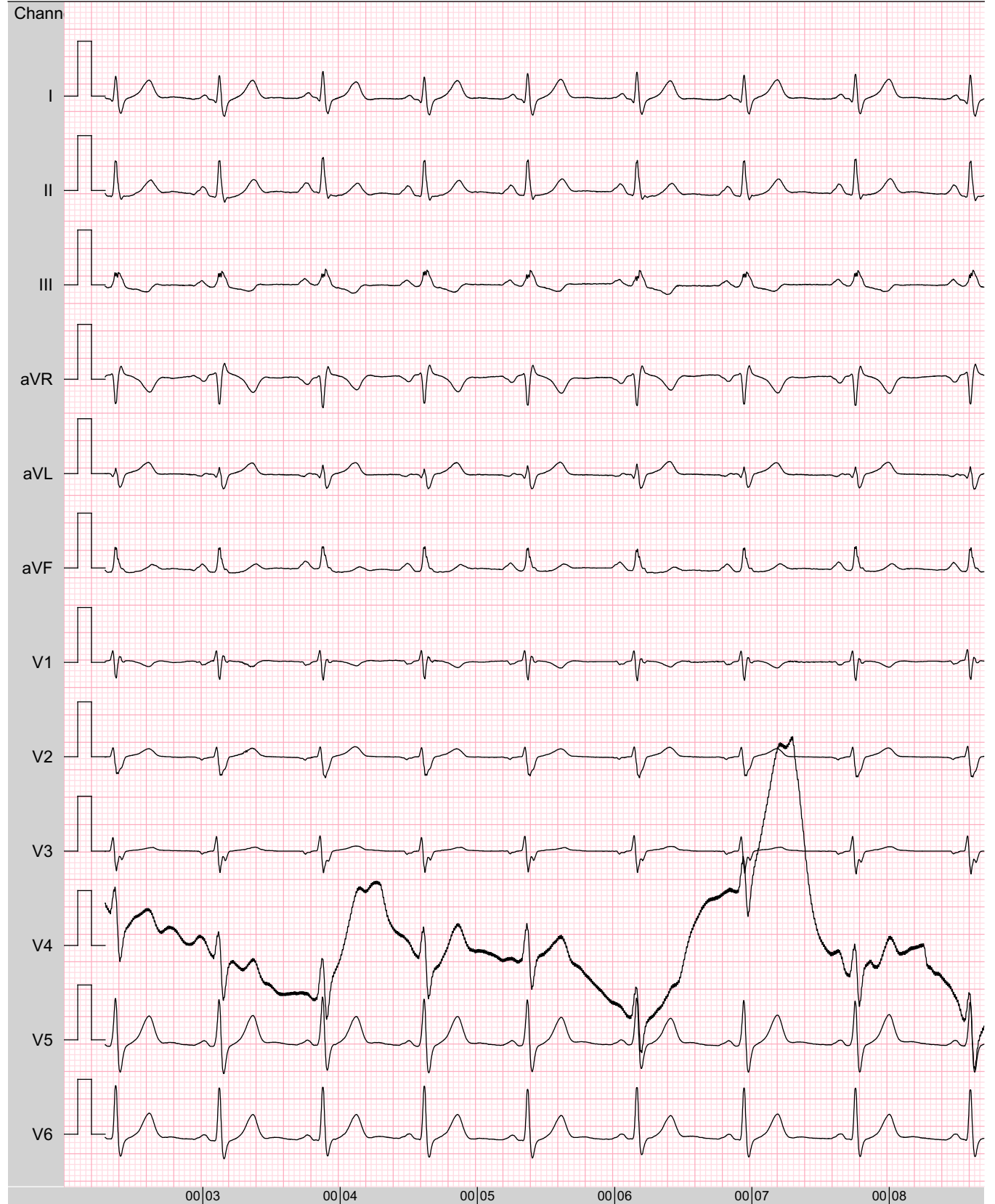

HR: 76 / P: 113 ms / PQ: 139 ms / QRS: 114 ms / QT: 371 ms / QTc B.: 418 ms (107%) / QTc disp.: 69 ms / QRS Axis: 87°